

## Neurofibrosarcoma of the mandible derived from neurofibromatosis

Juliane Piráquine Araujo<sup>a</sup>  , Jefferson Xavier de Oliveira<sup>a</sup>  , Viviana Lanel<sup>b</sup>  ,  
Marcelo Marcucci<sup>b</sup> 

**How to cite:** Araujo JP, Oliveira JX, Lanel V, Marcucci M. Neurofibrosarcoma of the mandible derived from neurofibromatosis: the importance of correct diagnosis. *Autops Case Rep* [Internet]. 2019 Oct-Dec;9(4):e2019094. <https://doi.org/10.4322/acr.2019.094>

### ABSTRACT

Neurofibrosarcoma is a rare malignant neoplasm of the head and neck region and accounts for 8% to 16% of all cases. Its origin is varied and may stem from cells of the peripheral nerves, develop *de novo*, or result from malignant transformation of preexisting neurofibromas. Because the features of neurofibrosarcomas are heterogeneous, the data retrieved during clinical examinations are of great aid for diagnosis. In this case, owing to clinical features and the fact that the patient had neurofibromatosis type 1, the hypothesis of neurofibrosarcoma was promptly established. The final diagnosis was confirmed by associating clinical, imaging, and pathological data. After the treatment, the patient has been followed up for 10 years, with no evidence of recurrence.

**Keywords:** Neurofibromatosis 1; Neurofibrosarcoma; Neurilemmoma

### INTRODUCTION

Neurofibrosarcoma (NFS), also known as malignant schwannoma or peripheral nerve sheath malignancy, is a rare malignant neoplasm of the head and neck region and accounts for 8% to 16% of all cases.<sup>1</sup> Its origin is varied. Some may stem from cells of peripheral nerves,<sup>2</sup> develop *de novo*,<sup>3</sup> or arise from malignant transformations of preexisting neurofibromas.<sup>1,3</sup> It is estimated that 50% of the cases are diagnosed in patients with neurofibromatosis type 1 (NF-1), which is also known as von Recklinghausen's disease.<sup>1,3-5</sup> Neurofibromatosis (NF) is an autosomal dominant, high-penetrance disease with a varied expression,

with NF-1 being the most common, accounting for 85% to 90% of cases. It is considered that 10% of patients with NF-1 develop NFS.<sup>5</sup> The treatment of choice for NFS is surgery, with or without radio- and chemotherapy. The prognosis is usually poor and may present locoregional or distant metastases, mainly to the lungs.<sup>6</sup>

NFS features are heterogeneous. Therefore, the data provided by the clinical examination are important, especially the presence of neurofibromas or other characteristics of the NF-1, thus directing the diagnostic hypotheses.

<sup>a</sup> Universidade de São Paulo, School of Dentistry, Department of Stomatology. São Paulo, SP, Brazil.

<sup>b</sup> Hospital Heliópolis, Department of Stomatology. São Paulo, SP, Brazil.



## CASE REPORT

A 14-year-old girl presented with the chief complaint of “increasing of neck volume and tooth mobility” with intense pain and left lower lip paresthesia over the last 6 months. During the

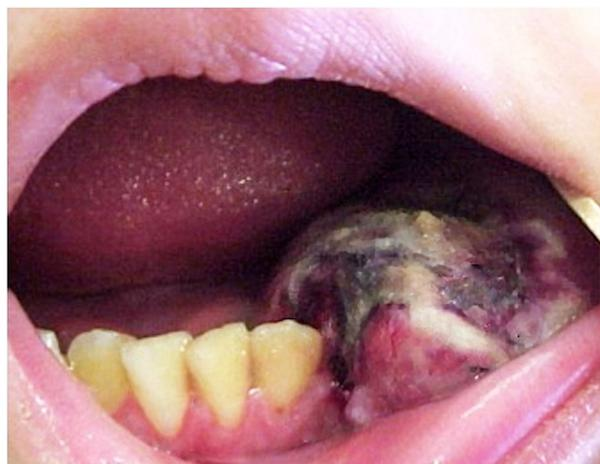

**Figure 1.** Intraoral examination shows a bulging lesion with central necrosis erupting the buccal and lingual cortical bone.

anamnesis, the mother reported that the patient had NF-1, diagnosed in childhood, but did not present the classical signs of neurofibromas, *café au lait* macules, or Lisch nodules.

On examination, facial asymmetry was observed because of an increased volume of the mandible and the left submandibular region, which extended from the chin to the angle of the mandible. The skin was normal, and the regional lymph nodes presented inflammatory features. The intraoral examination of the corresponding lesion revealed an erythematous bulging lesion of the buccal and lingual cortical bone, with central necrosis in the left posterior mandible that extended from the canine to the second molar. Easy bleeding occurs on tooth dislocation (Figure 1).

Computed tomography revealed the rupture of the lingual and buccal cortical bone. The tumor was a solid lesion with a density similar to that of the soft tissues (Figure 2A and 2B). Similarly, magnetic resonance imaging (MRI) presented the involvement of the buccal and lingual lesion (Figure 2C and 2D).



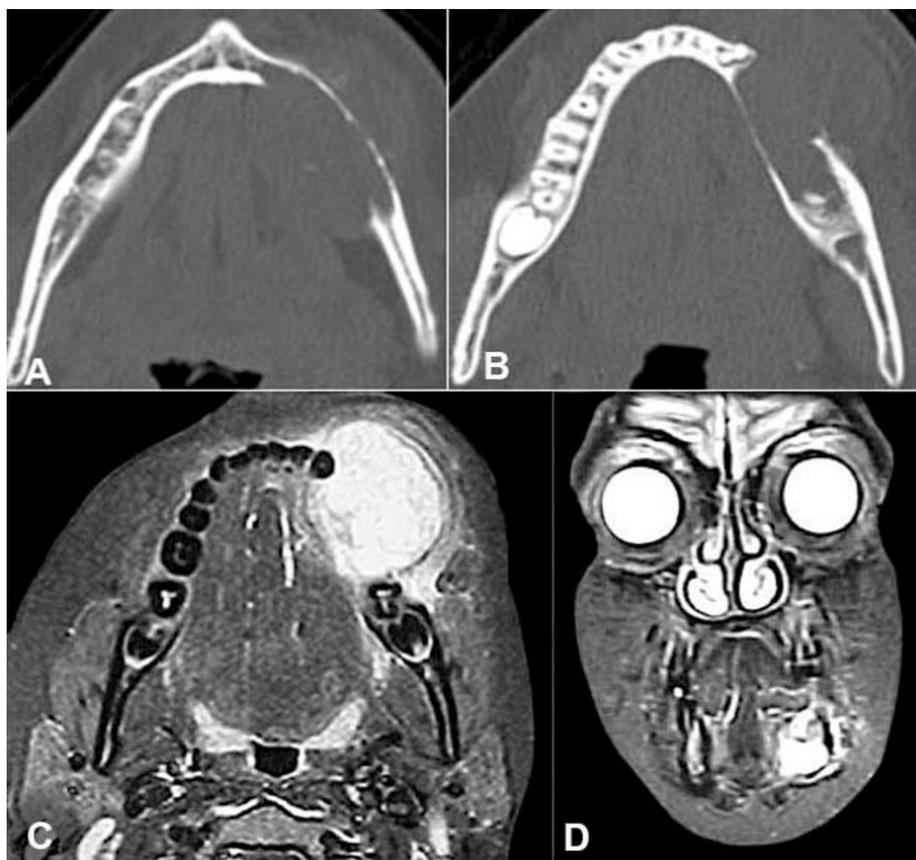

**Figure 2.** **A and B** - Axial computed tomography of the mandible revealing the rupture of the lingual and buccal cortical bone. **C and D** - Facial magnetic resonance imaging C axial plane and D coronal plane. Images weighted in T2 revealing the size and the projection of the buccal and lingual lesion.

The three-dimensional reconstruction clearly illustrates the tumor extent, showing irregular bone resorption and destruction of the basal mandible (Figure 3).

Due to these clinical features, and the patient's previous diagnosis of NF-1, the hypothesis of NFS was established and an incisional biopsy was performed. The anatomopathological examination showed a tumor with high cellularity, composed of irregularly organized spindle cells with occasional "spine" and some "Verocay-like" forms, arranged in loose and myxoid areas in an abrupt transition. The nuclei were intensely atypical and exhibited hyperchromatism, pleomorphism, and occasional mitotic figures. There

was necrosis in up to 20% of the tumor extent (Figure 4).

The immunohistochemical panel was characterized by the focal positivity for vimentin, HHF-35, and p53 actin and negativity for S-100, desmin, and CD99 (Figure 5). The Ki-67 was positive in 95% to 98% of the tumor cells.

The final diagnosis of NFS was established by associating the clinical, imaging, and pathological data. The treatment of choice was neoadjuvant chemotherapy and segmental mandibulectomy (Figure 6). After surgery, chemotherapy and adjuvant radiotherapy were performed. The patient has been in the follow-up for 10 years, with no evidence of recurrence.



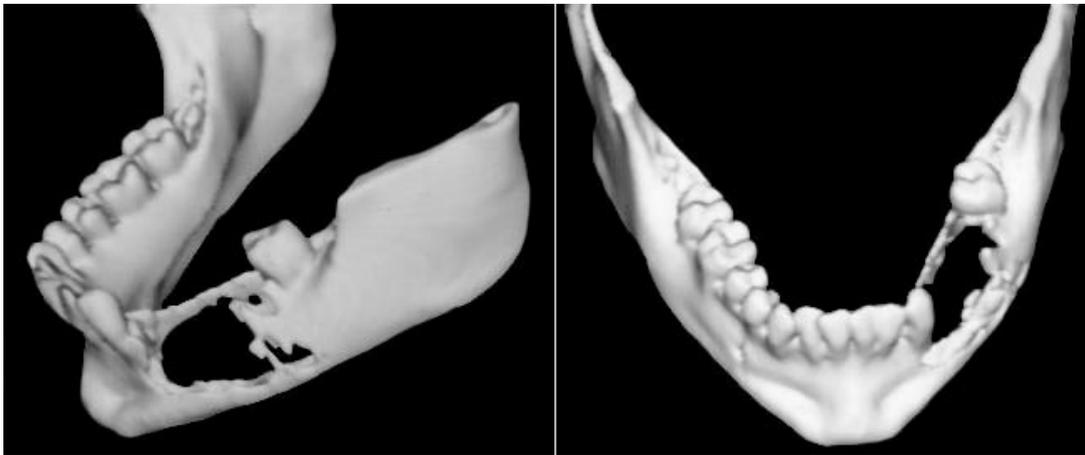

**Figure 3.** Three-dimensional reconstruction of the mandible illustrating the tumor extent with irregular bone resorption.



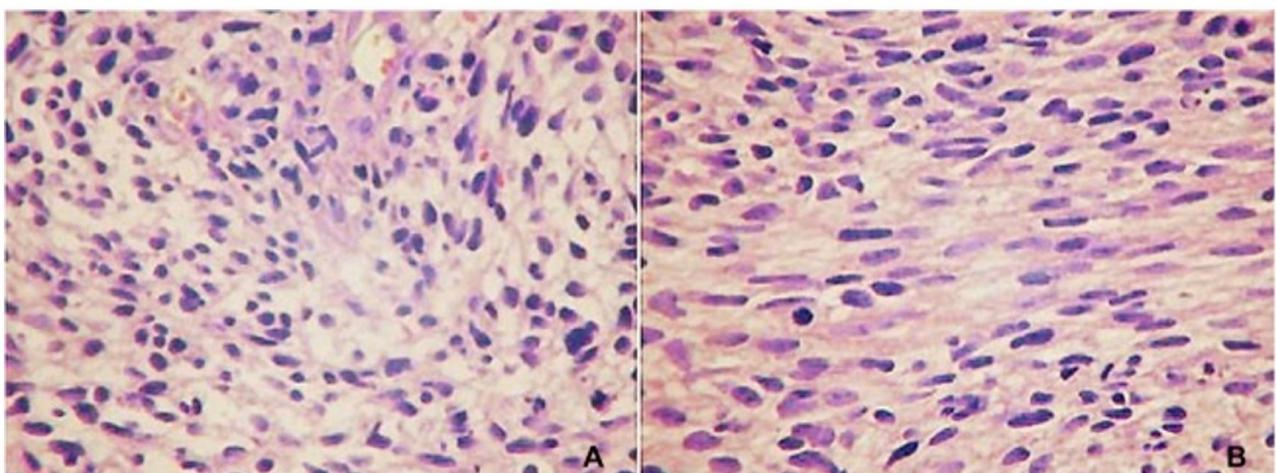

**Figure 4.** Photomicrographs of the tumor. **A** - Cellular arrangements in loose bundles, perivascular disposition, and areas of myxoid aspect. The cells are elongated, with poorly defined borders, and the nuclei are equally elongated and atypical (HE, 400 $\times$ ). **B** - Cellular arrangements in bundles with occasional "fishbone" arrangement, fibrosarcoma-like. Note the presence of mitoses (HE, 400 $\times$ ).



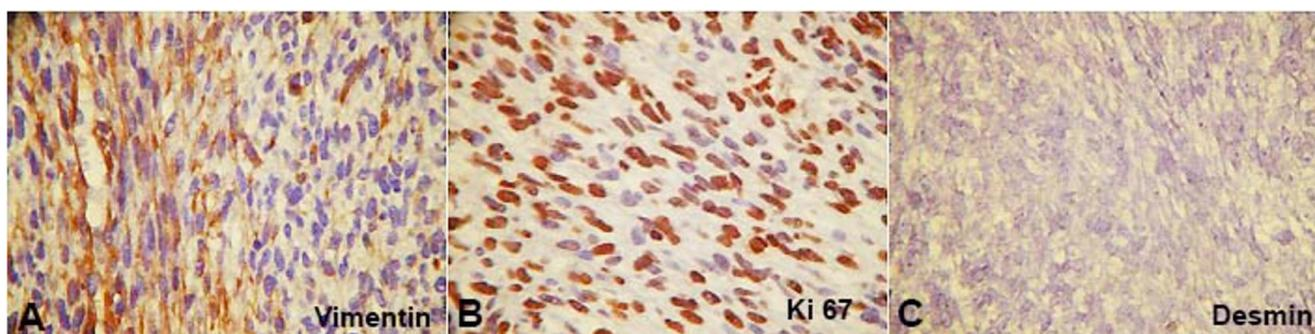

**Figure 5.** Photomicrographs of the tumor. **A** - Streptavidin-biotin-peroxidase. Mayer's hematoxylin and diaminobenzidine. Occasional vimentin positivity. **B** - Streptavidin-biotin-peroxidase. Mayer's hematoxylin and diaminobenzidine. Ki-67 proliferative index. **C** - Streptavidin-biotin-peroxidase. Mayer's hematoxylin and diaminobenzidine. Negativity to desmin.



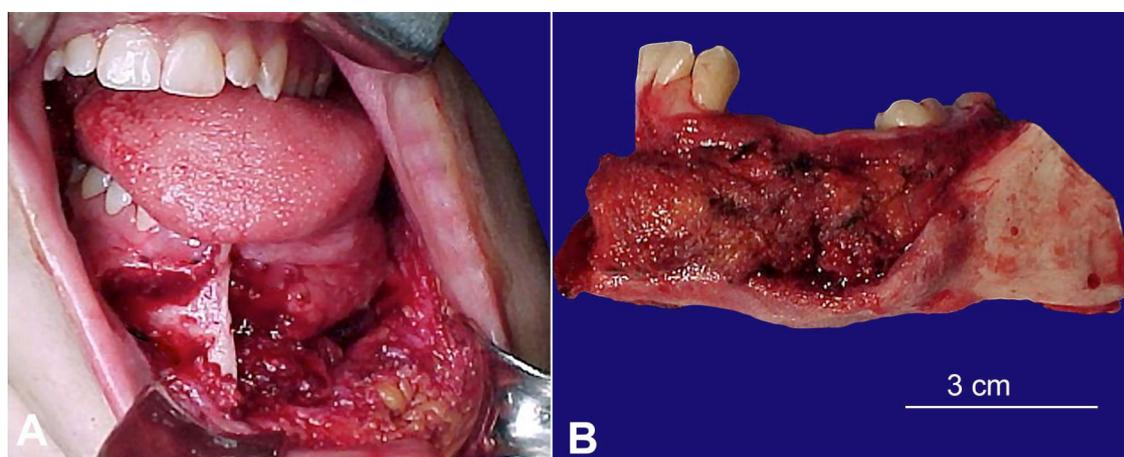

**Figure 6.** **A** - Intraoperative view of the segmental mandibulectomy. **B** - Resected surgical.

## DISCUSSION

NFS may present unusual clinical and imaging features.<sup>1</sup> The clinical characteristic of NFS is its rapid growth, either asymptomatic or painful, accompanied by paresthesia, muscular atrophy, and weakness. The tumor margins are irregular, and there may be ulcerations on the surface.<sup>3</sup> In this case, the patient complained of pain and lip paresthesia, and the surface was ulcerated.

The mandible, lip, and buccal mucosa are the most commonly involved sites in the oral cavity affected by NFS.<sup>1</sup> Intraosseous NFS of the mandible may present with an increased volume of the mandibular canal or mental foramen.<sup>7,8</sup> In some cases, the radiographic findings suggest malignancy as an irregularity of the margins of the lesion.<sup>7</sup> In our case, we could observe the extensive destruction of the mandibular base, the loss of the mandibular canal definition, and the ill-defined margins observed on imaging examinations.

Histologically, NFS is composed of spindle cells, with elongated, rounded, or bulky nuclei, presenting hyperchromatism and varying degrees of pleomorphism.<sup>1,3</sup> The stroma is usually fibrotic or myxomatous where heterotrophic elements such as mature bone or cartilaginous islets, skeletal muscle, glands and sites of hemorrhage, and necrosis can be found.<sup>3</sup> The presence of spindle cells with atypical nuclei in our case was consistent with a lesion of malignant mesenchymal origin, that is, a sarcoma. The final diagnosis of NFS by conventional methods of anatomic-pathological examination is difficult to establish<sup>1</sup> because the characteristics are similar to those of other sarcomas that present spindle cell proliferation such as fibrosarcoma, leiomyosarcoma, monophasic synovial sarcoma, epithelioid sarcoma, and malignant fibrous histiocytoma.<sup>1,5,7</sup> Usually, the only histological distinction between these sarcomas and NFS is their

origin of nerve branches,<sup>9</sup> which was not observed in our case.

The precise diagnosis can be established with the aid of the electron microscopy and immunohistochemistry. The biological marker mostly used is S-100, which is positive in 17% to 56% of cases of NFS.<sup>10,11</sup> It is a specific protein for nerve tissue<sup>12</sup> and is observed in numerous cells originating from the neural crest, including Schwann cells.<sup>1</sup> The immunohistochemical panel of this case showed negativity for the S-100 protein, which as already mentioned, is negative in approximately 50% of cases; focal positivity for the intermediate vimentin filament, present in fibroblasts, demonstrating the mesenchymal origin of the tumor; and negativity for desmin present in smooth and skeletal muscles, thus ruling out the muscular origin of the tumor. Positivity for the Ki-67 protein and proliferative index of 95% to 98% demonstrated rapid growth and aggressiveness of the tumor. The final diagnosis was established as NFS according to the morphologic features and immunohistochemical panel.

There are different points of view regarding the treatment of NFS. Radical surgery is imperative<sup>1,3</sup>, and complementary radiotherapy increases the patient's survival rate by 5 years.<sup>13,14</sup> Radiotherapy may also be used in cases of local recurrence and inoperable tumors.<sup>3</sup> Some authors argue that using radiotherapy as the first treatment method leads to poor results<sup>15</sup> and supports postsurgical radiation.<sup>16</sup> In a study<sup>17</sup> of head and neck sarcomas, the authors proposed combined surgery and radiotherapy in cases of advanced tumors (larger than 5 cm), whereas they opted for only surgery for lesions of smaller sizes. In cases of total irresectability of the tumor, palliative radiotherapy and chemotherapy sessions were provided.<sup>17</sup> In some studies<sup>13,18</sup>, the indication of chemotherapy is controversial. The patient was initially treated with neoadjuvant chemotherapy to reduce the lesion size, followed by radical surgery with free margins, associated with radiotherapy and chemotherapy. This method was chosen based on the tumor extent (larger than 5 cm), its aggressive behavior with high Ki-67, and its high indices of locoregional and distant recurrences and metastases, which represents approximately 33% of cases.<sup>16,19</sup>

High rates of recurrence following multimodality therapy in early disease, low response rates to cytotoxic chemotherapy in advanced disease, and propensity for rapid disease progression and high mortality<sup>19</sup> make the prognosis of NFS poor<sup>19-21</sup>, with a 5-year survival

rate ranging from 15% to 30%<sup>21</sup> for patients with NF-1. Locoregional or distant metastasis may occur<sup>4,5</sup> mainly in the lungs.<sup>6</sup> The lymph nodes are rarely affected.<sup>1,6,14</sup> The development of new, worsening, or persistent pain in the neurofibroma of a patient with NF-1 is an important symptom that should always be conscientiously evaluated.<sup>19</sup> Our patient has been followed up for 10 years, with no evidence of recurrence or metastasis, possibly because of better investigation and fast intervention at earlier stages of disease in patients with NF-1 due to improvements in imaging and diagnostic techniques.

NFS may present different clinical and imaging features, with MRI being the most useful imaging modality for characterizing the anatomical extent of the tumor.<sup>19</sup> The biopsy is fundamental for the final diagnosis. Despite the fact that anatomopathological presentation is very similar to other sarcomas, immunohistochemistry is usually necessary to confirm the diagnosis. In the present case, knowing that the patient had NF-1, NFS was the initial working diagnosis.

The patient's mother signed the consent declaration after this research was approved by the Research Ethical Committee of the Hospital.

## REFERENCES

1. DiCerbo M, Sciubba JJ, Sordill WC, DeLuke DM. Malignant Schwannoma of the palate: a case report and review of the literature. *J Oral Maxillofac Surg.* 1992;50(11):1217-21. [http://dx.doi.org/10.1016/0278-2391\(92\)90157-U](http://dx.doi.org/10.1016/0278-2391(92)90157-U). PMID:1403279.
2. Baetz FO, Shackelford J. Schwannoma of the inferior alveolar nerve. *J Oral Surg.* 1951;9(4):331-3. PMID:14881007.
3. Hujala K, Martikainen P, Minn H, Grénman R. Malignant nerve sheath tumors of the head and neck: four case studies and review of the literature. *Eur Arch Otorhinolaryngol.* 1993;250(7):379-82. <http://dx.doi.org/10.1007/BF00180380>. PMID:8286100.
4. Upton LG, Hayward JR, Kerr DA. Neurofibrosarcoma of the mandible. *J Oral Surg.* 1977;35(6):504-6. PMID:266068.
5. Neville BW, Hann J, Narang R, Garen P. Oral neurofibrosarcoma associated with neurofibromatosis type 1. *Oral Surg Oral Med Oral Pathol.* 1991;72(4):456-61. [http://dx.doi.org/10.1016/0030-4220\(91\)90560-Y](http://dx.doi.org/10.1016/0030-4220(91)90560-Y). PMID:1923446.
6. Hoffmann DF, Everts EC, Smith JD, Kyriakopoulos DD, Kessler S. Malignant nerve sheath tumor of the head and neck. *Otolaryngol Head Neck Surg.* 1988;99(3):309-

314. <http://dx.doi.org/10.1177/019459988809900308>. PMID:3141872.
7. Shirasuna K, Fukuda Y, Kitamura R, et al. Malignant schwannoma of the mandible. *Int J Oral Maxillofac Surg*. 1986;15(6):772-6. [http://dx.doi.org/10.1016/S0300-9785\(86\)80122-3](http://dx.doi.org/10.1016/S0300-9785(86)80122-3). PMID:3100683.
8. Piatelli A, Angelone A, Pizzicannella G, Piatelli M. Malignant schwannoma of the tongue: Report of a case and review of the literature. *Acta Stomatol Belg*. 1984;81(3):213-25. PMID:6595943.
9. Batsakis JK. *Tumors of the head and neck*. Williams & Wilkins, Baltimore; 1974. p. 231-49: Tumours of the peripheral nervous system.
10. Matsunou H, Shimoda T, Kakimoto S, Yamashita H, Ishikawa E, Mukai M. Histopathologic and immunohistochemical study of malignant tumors of peripheral nerve sheath. *Cancer*. 1985;56(9):2269-79. [http://dx.doi.org/10.1002/1097-0142\(19851101\)56:9<2269::AID-CNCR2820560922>3.0.CO;2-#](http://dx.doi.org/10.1002/1097-0142(19851101)56:9<2269::AID-CNCR2820560922>3.0.CO;2-#). PMID:4052971.
11. Nakajima T, Watanabe S, Sato Y, Kameya T, Hirota T, Shimosato Y. An immunoperoxidase study of S-100 protein distribution in normal and neoplastic tissue. *Am J Surg Pathol*. 1982;6(8):715-27. <http://dx.doi.org/10.1097/00000478-198212000-00003>. PMID:6301296.
12. Moore BW. Chemistry and biology of two proteins, S-100 and 14-3-2, specific to the nervous system. *Int Rev Neurobiol*. 1972;15:215-25. [http://dx.doi.org/10.1016/S0074-7742\(08\)60332-3](http://dx.doi.org/10.1016/S0074-7742(08)60332-3). PMID:4571769.
13. Baillet JW, Abemayor E, Andrews JC, Rowland JP, Fu YS, Dawson DE. Malignant nerve sheath tumors of head and neck: a combined experience from two university hospitals. *Laryngoscope*. 1991;101(10):1044-9. <http://dx.doi.org/10.1288/00005537-199110000-00003>. PMID:1921630.
14. Hutcherson RW, Jenkins HA, Canalis RF, Handler SD, Eichel BS. Neurogenic sarcoma of the head and neck. *Arch Otolaryngol*. 1985;105(5):267-70. <http://dx.doi.org/10.1001/archotol.1979.00790170037010>. PMID:435150.
15. Das Gupta TK, Brasfield RD. Solitary malignant schwannoma. *Ann Surg*. 1970;171(3):419-28. <http://dx.doi.org/10.1097/00000658-197003000-00016>. PMID:5416584.
16. Pisciolli F, Antolini M, Pusioli T, Dalri P, Lo Bello MD, Mair K. Malignant schwannoma of the submandibular gland. A case report. *ORL J Otorhinolaryngol Relat Spec*. 1986;48(3):156-61. <http://dx.doi.org/10.1159/000275861>. PMID:3714198.
17. Franco JLB, Graniel CML, Gonzáles EG, García AM. Sarcomas de cabeza y cuello. *Rev Inst Nac Cancerol (Mex)*. 1997;43(4):184-8.
18. Storm FK, Eilber FR, Mirra J, Morton DL. Neurofibrosarcoma. *Cancer*. 1980;45(1):126-9. [http://dx.doi.org/10.1002/1097-0142\(19800101\)45:1<126::AID-CNCR2820450122>3.0.CO;2-U](http://dx.doi.org/10.1002/1097-0142(19800101)45:1<126::AID-CNCR2820450122>3.0.CO;2-U). PMID:6766081.
19. Farid M, Demicco EG, Garcia R, et al. Malignant peripheral nerve sheath tumors. *Oncologist*. 2014;19(2):193-201. <http://dx.doi.org/10.1634/theoncologist.2013-0328>. PMID:24470531.
20. Bao X, Kong X, Yang C, Wu H, Ma W, Wang R. Targeted next-generation sequencing of malignant peripheral nerve sheath tumor of the pterygopalatine fossa with intracranial metastatic recurrence. *Medicine (Baltimore)*. 2018;97(4):e9636. <http://dx.doi.org/10.1097/MD.0000000000009636>. PMID:29369179.
21. Ghosh BC, Ghosh L, Huvos AG, Fortner JG. Malignant schwannoma – A clinicopathologic study. *Cancer*. 1973;31(1):184-90. [http://dx.doi.org/10.1002/1097-0142\(197301\)31:1<184::AID-CNCR2820310126>3.0.CO;2-8](http://dx.doi.org/10.1002/1097-0142(197301)31:1<184::AID-CNCR2820310126>3.0.CO;2-8). PMID:4683036.

**Author contributions:** All authors equally contributed for the manuscript design and conception. Similarly all authors collectively proofread the manuscript and approved for publication.

**Conflict of interest:** None

**Financial support:** None

**Submitted on:** February 6<sup>th</sup>, 2019

**Accepted on:** April 8<sup>th</sup>, 2019

### Correspondence

Juliane Piráquine Araujo

Department of Stomatology – School of Dentistry – University of São Paulo

Av. Prof. Lineu Prestes, 2227 – São Paulo/SP – Brazil

CEP: 05508-000

Phone: +55-(11)-3091-7831

[ju\\_piragine@hotmail.com](mailto:ju_piragine@hotmail.com)